

Cráneo

- 22 huesos
- Neurocráneo
- Viscerocráneo
- Calota
- Dientes



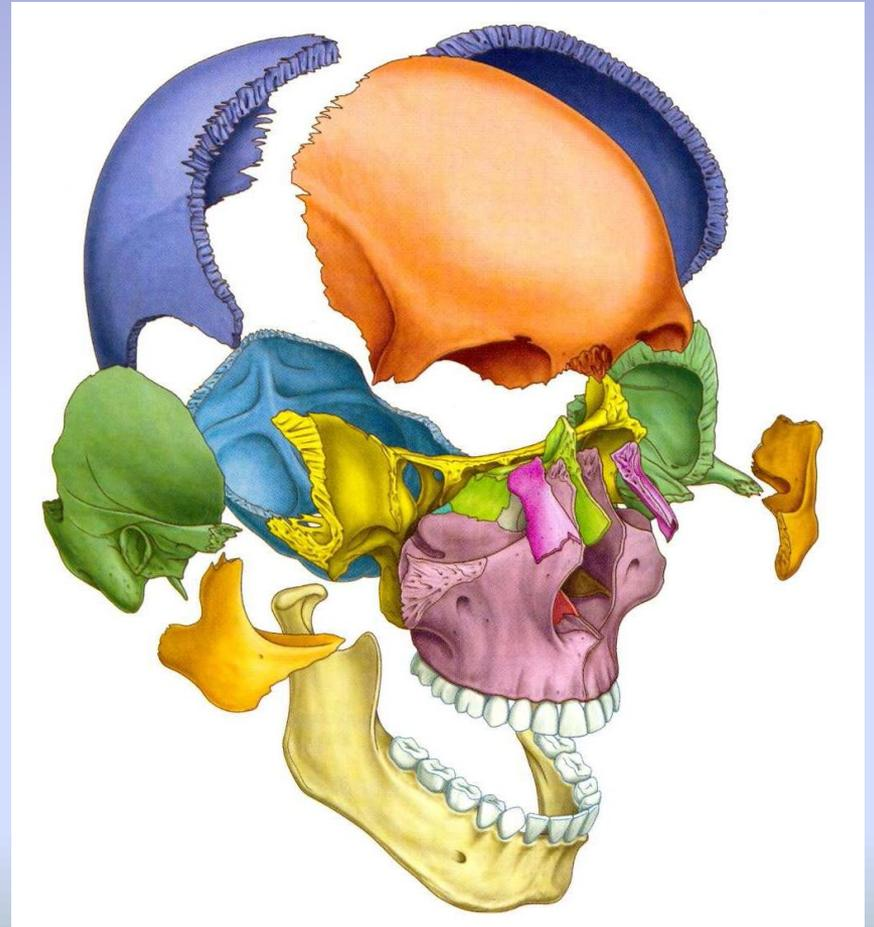

Huesos del cráneo

Neurocráneo 8

- Frontal 1
- Parietal 2
- Temporal 2
- Occipital 1
- Esfenoides 1
- Etmoides 1

Viscerocráneo 14

- Nasal 2
- Maxilar 2
- Cigomático 2
- Lacrimal 2
- Conchas nasales 2
- Palatino 2
- Vómer 1

- Mandíbula 1

Plano horizontal de Frankfort



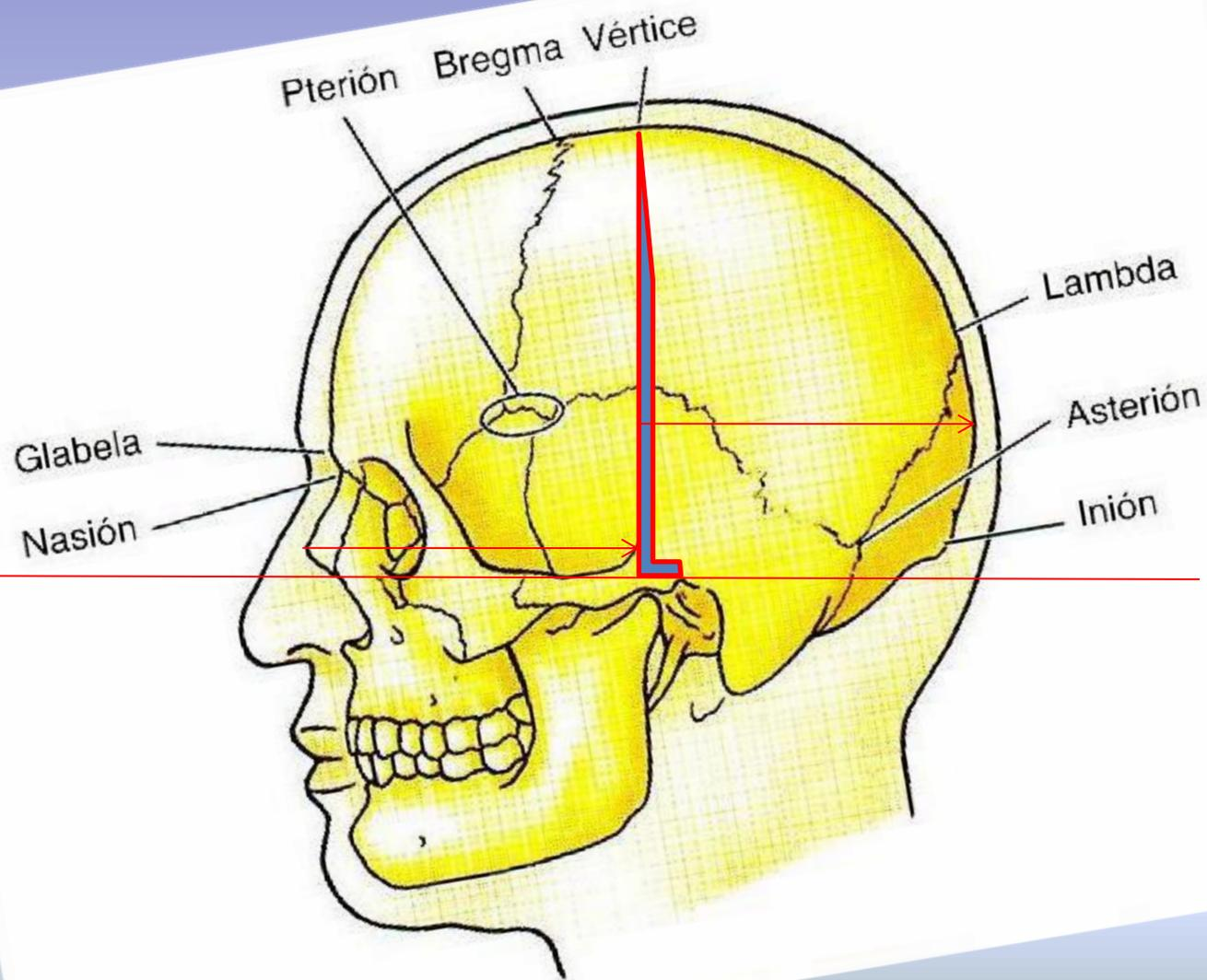

Fontanelas

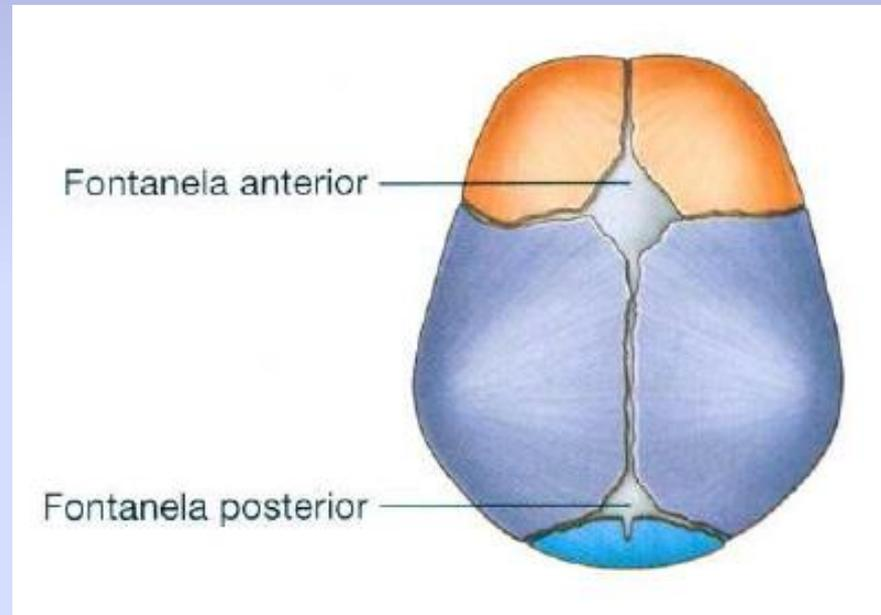

Hueso Frontal

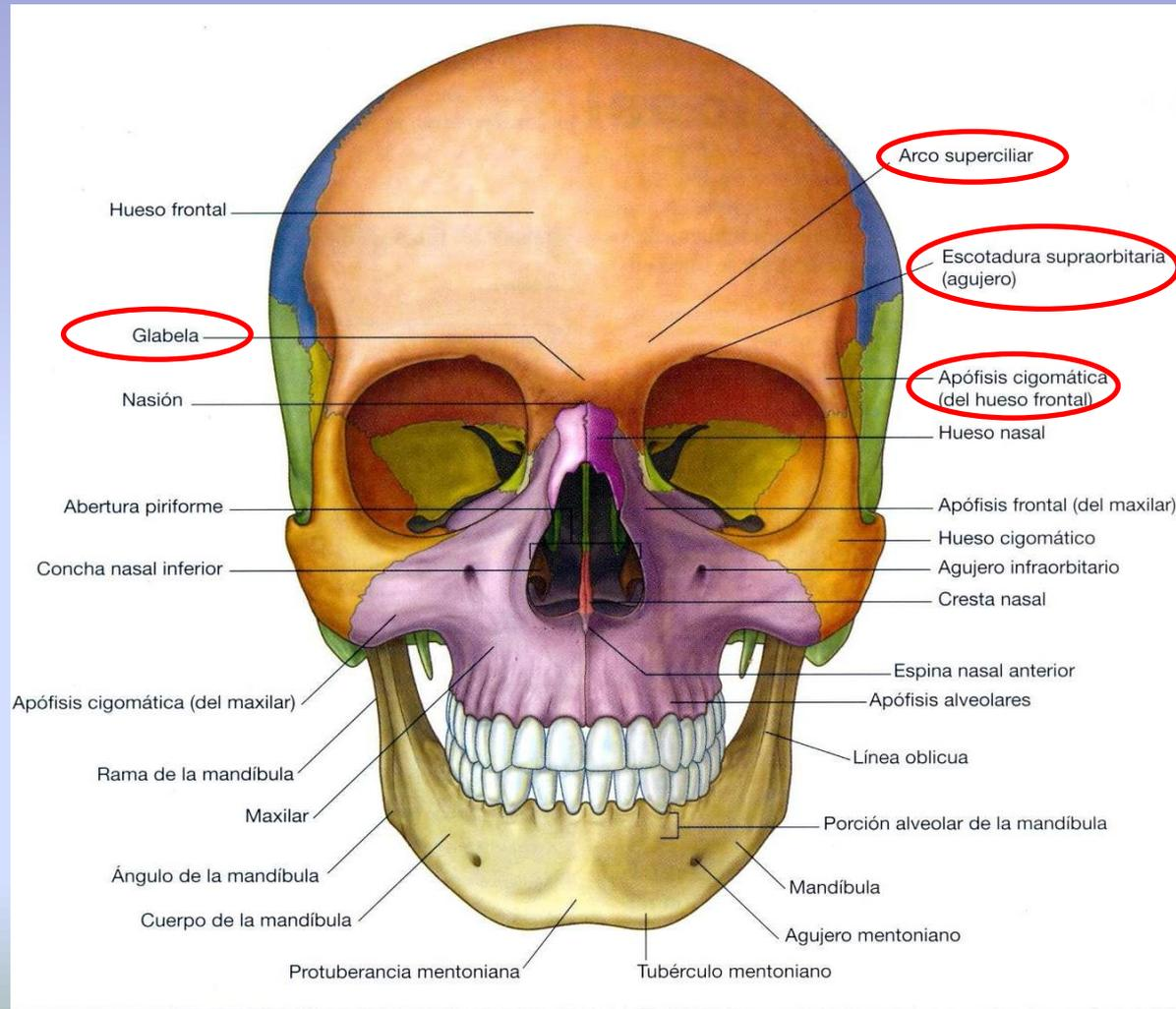

Huesos Cigomáticos y Nasales

- Reborde orbitario
- Nasión: centro de sutura frontonasal



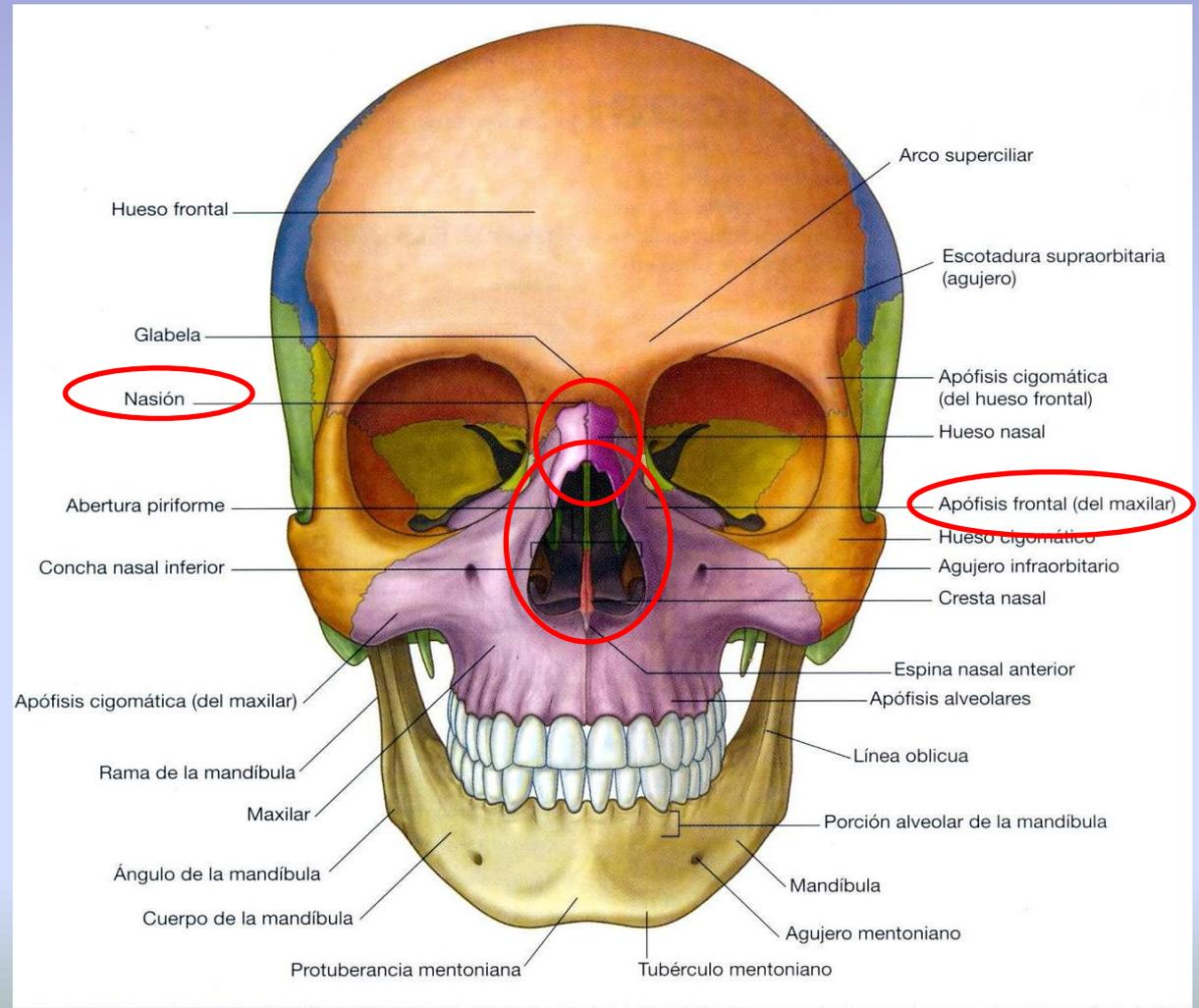

Huesos Conchas Nasales y Vómer

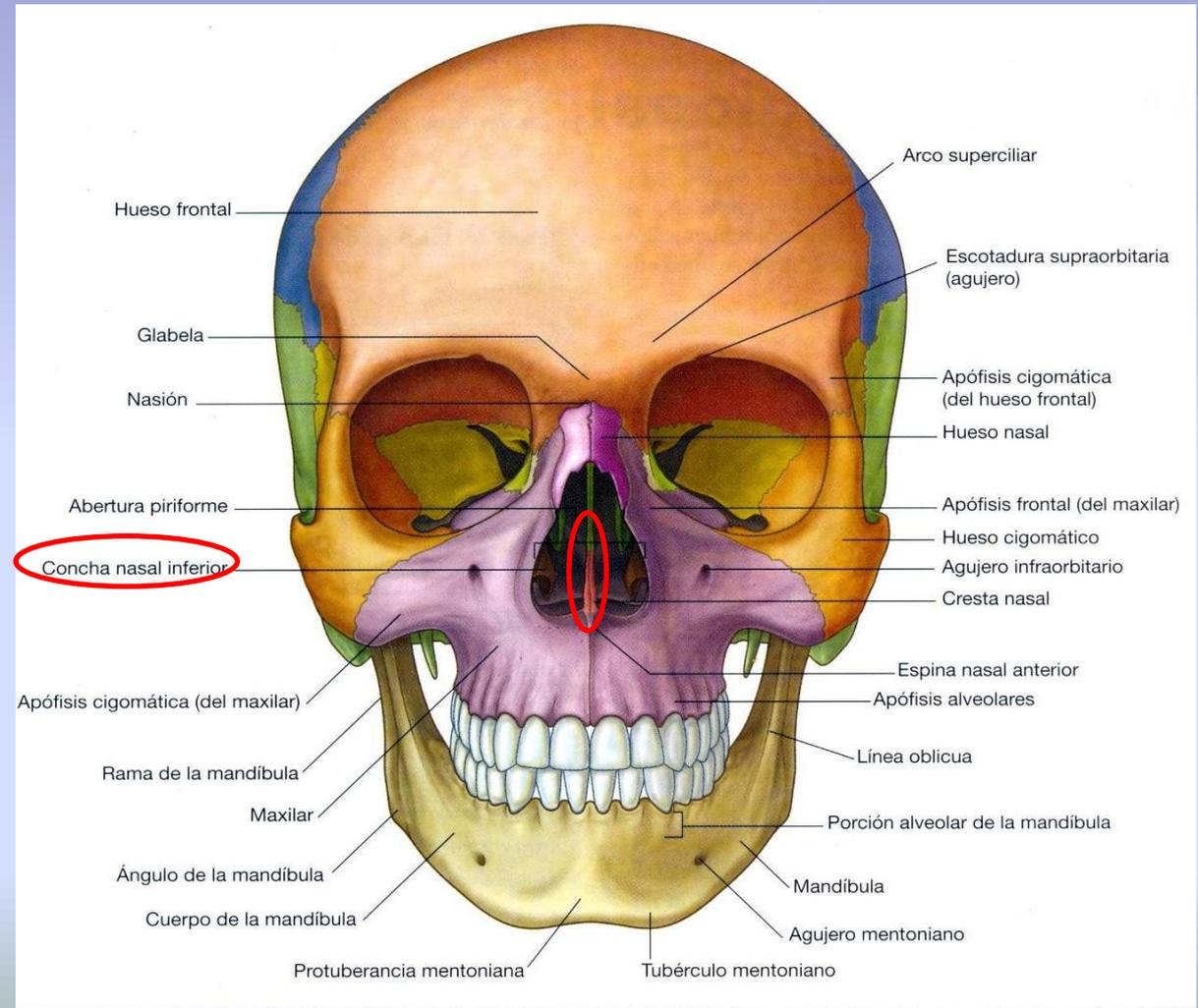

Huesos Maxilares

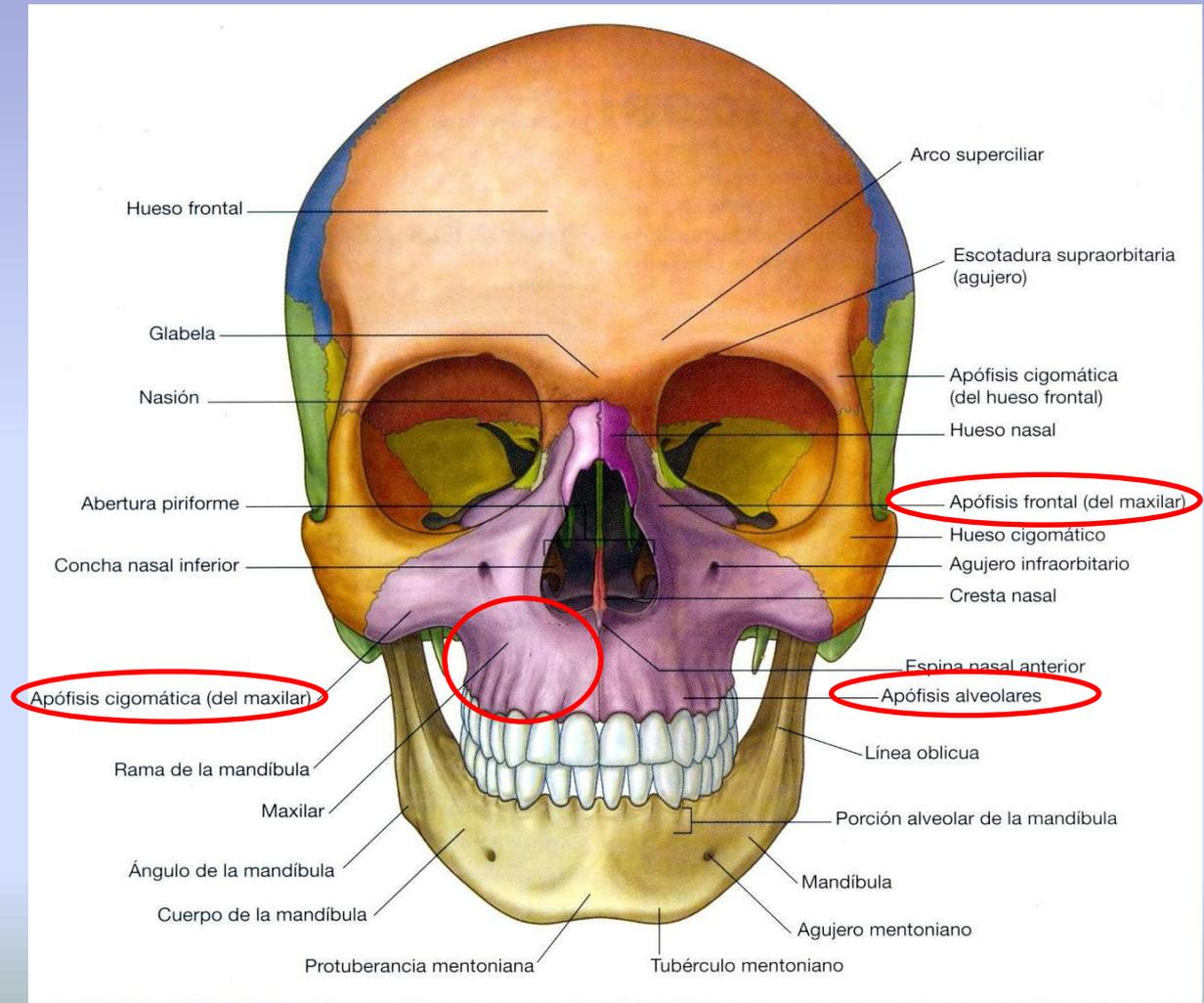

Hueso Mandíbula

- Base
- Porción alveolar



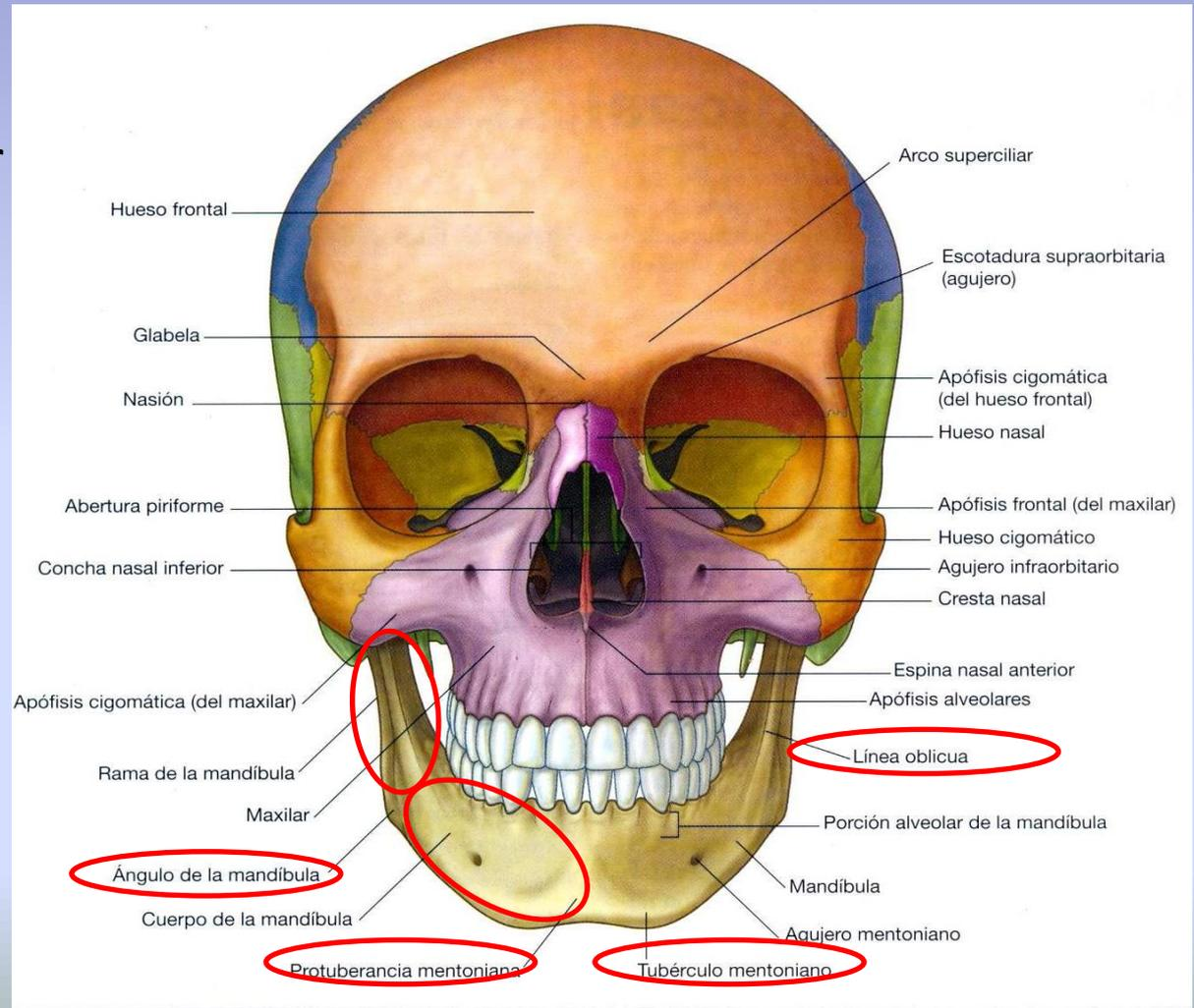

Vista lateral



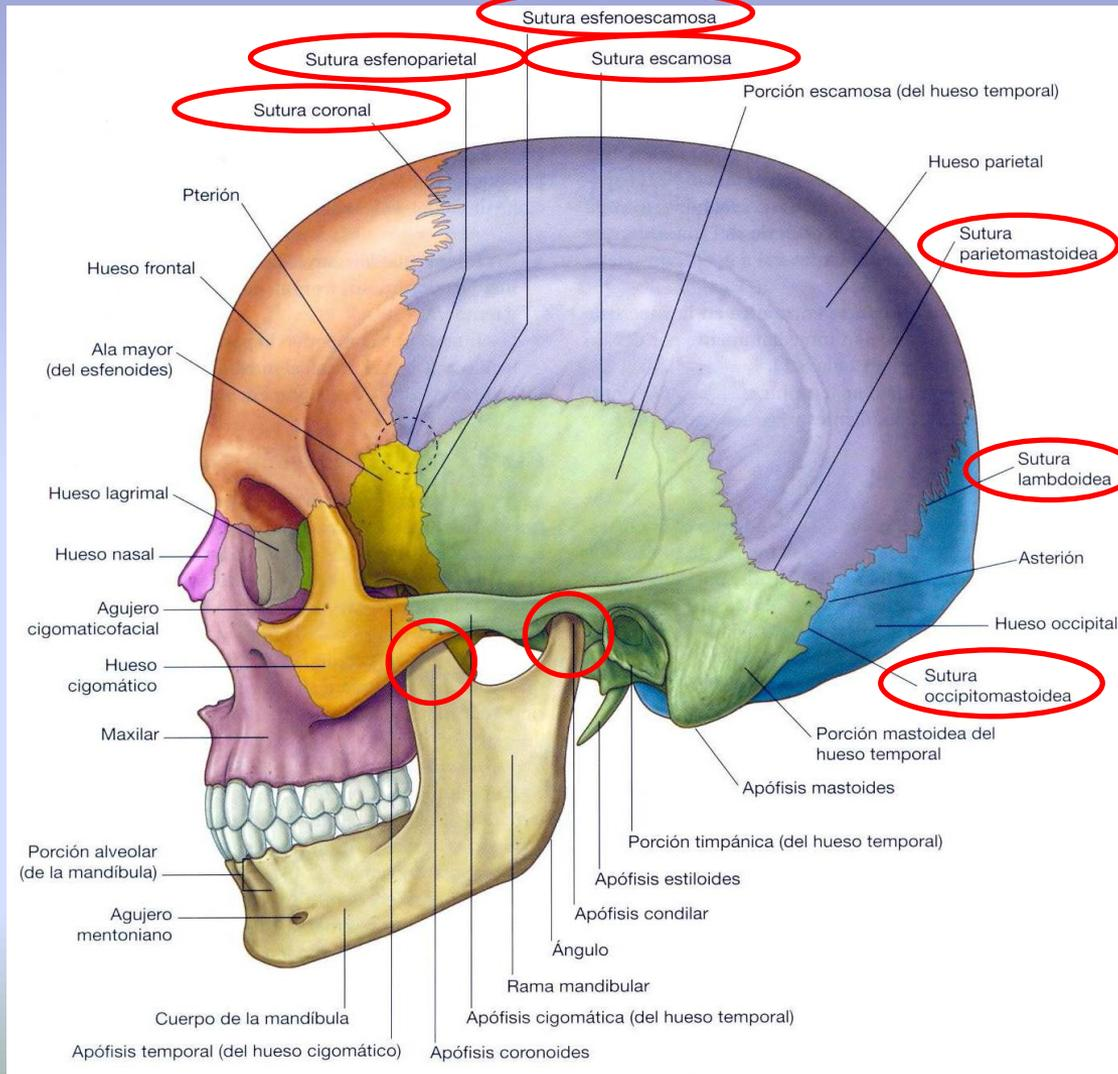

Huesos Temporales



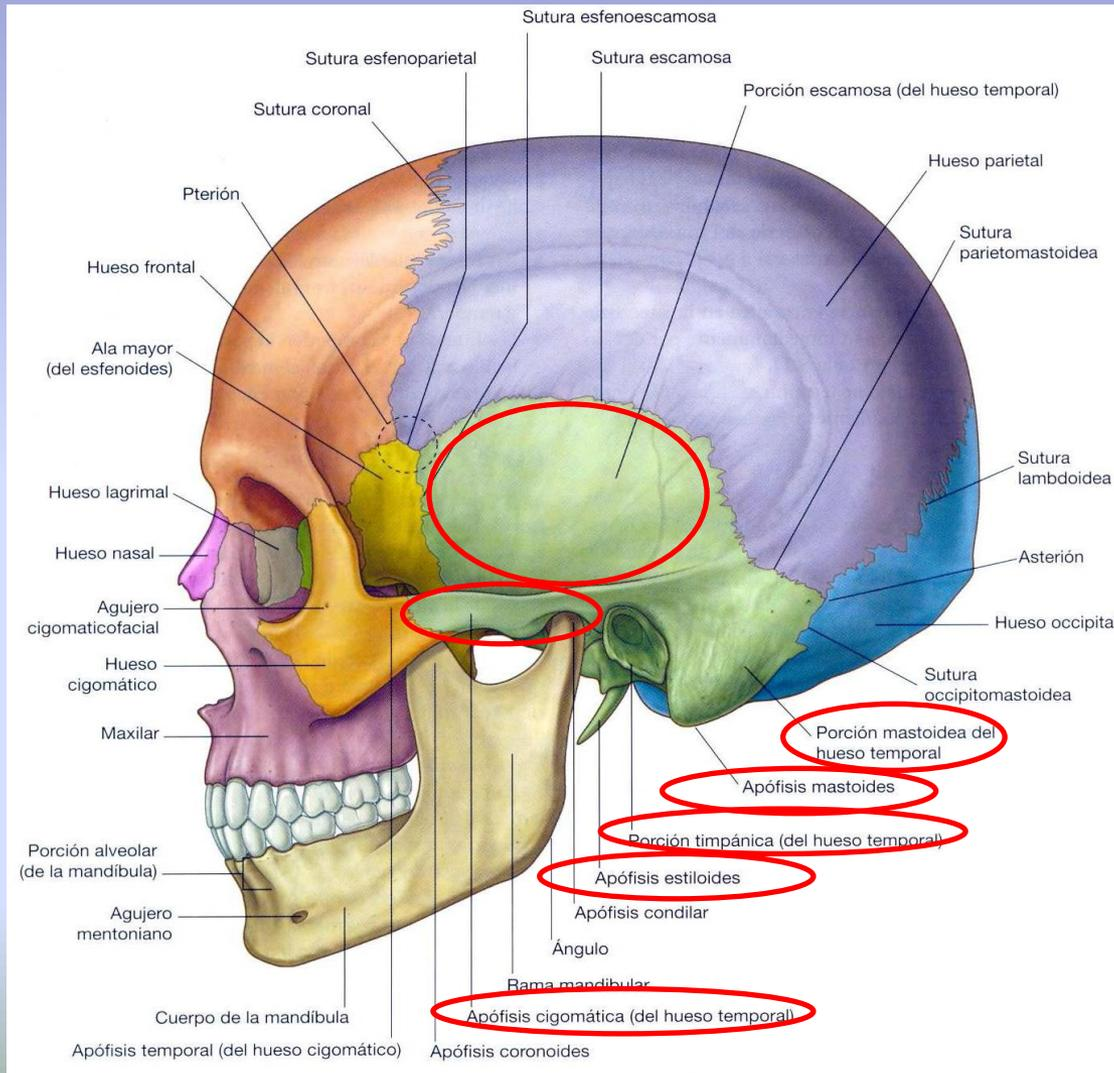

Huesos Parietales



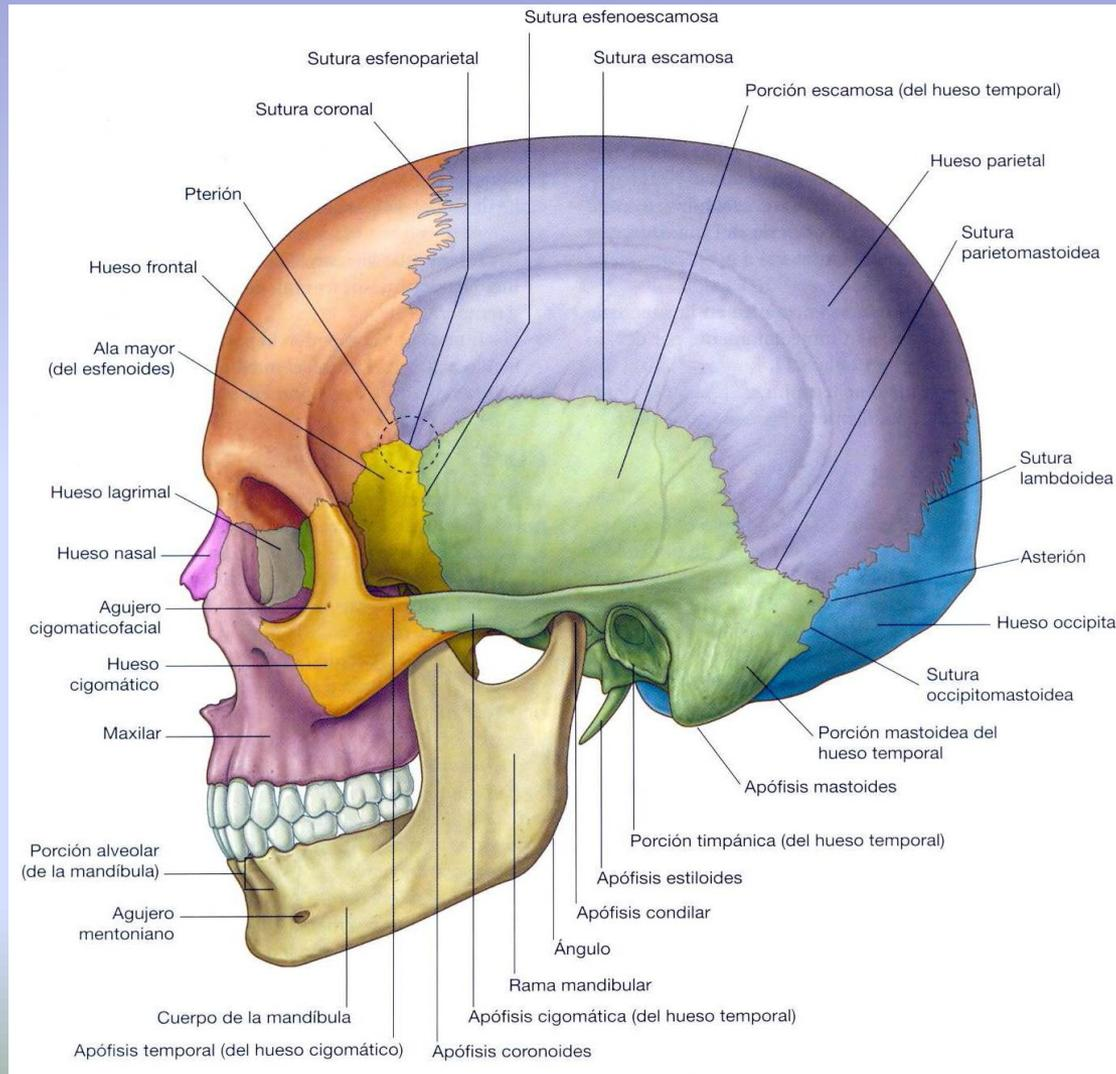

Huesos Lacrimales y Hueso Esfenoides



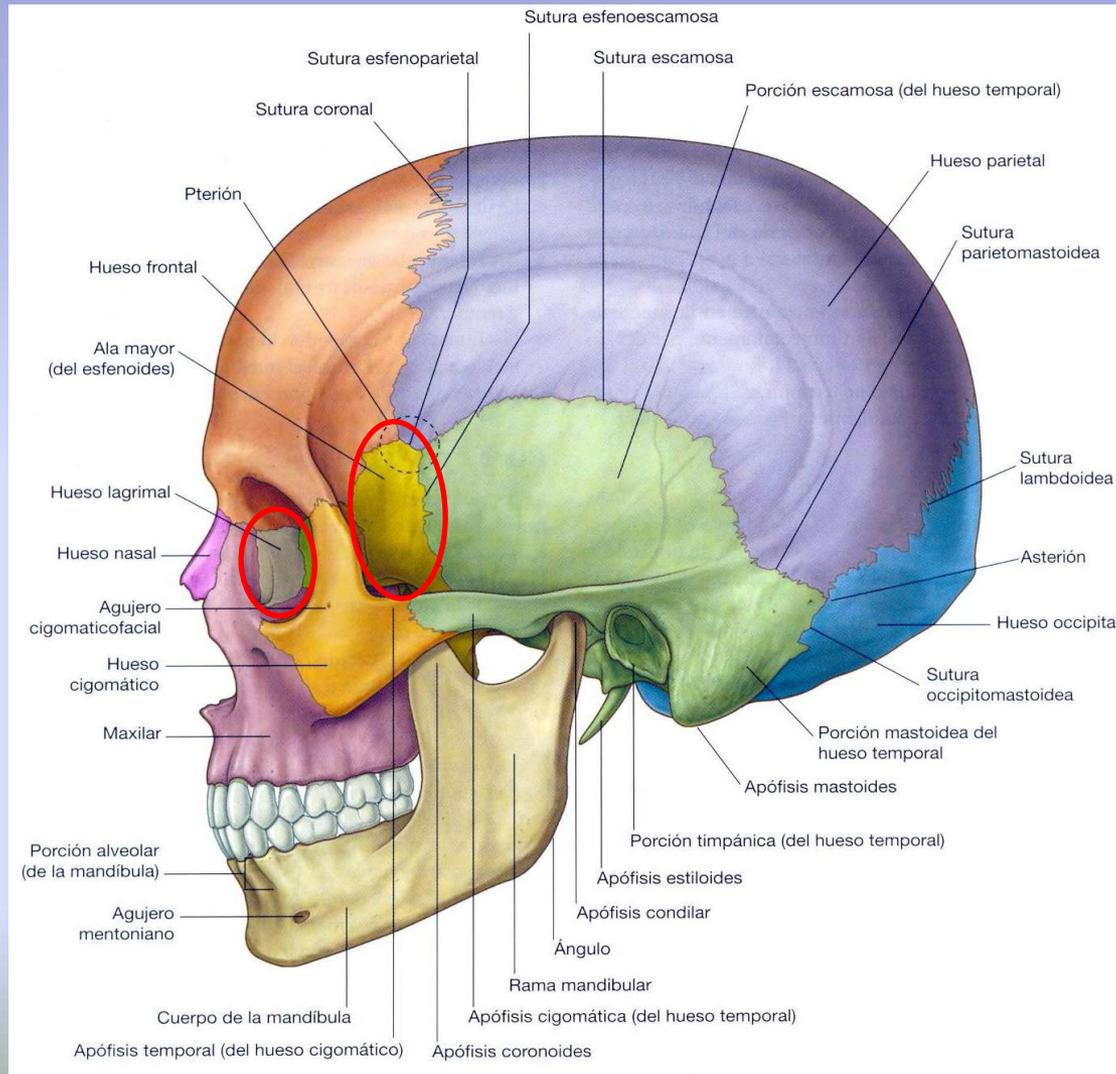

Hueso Esfenoides



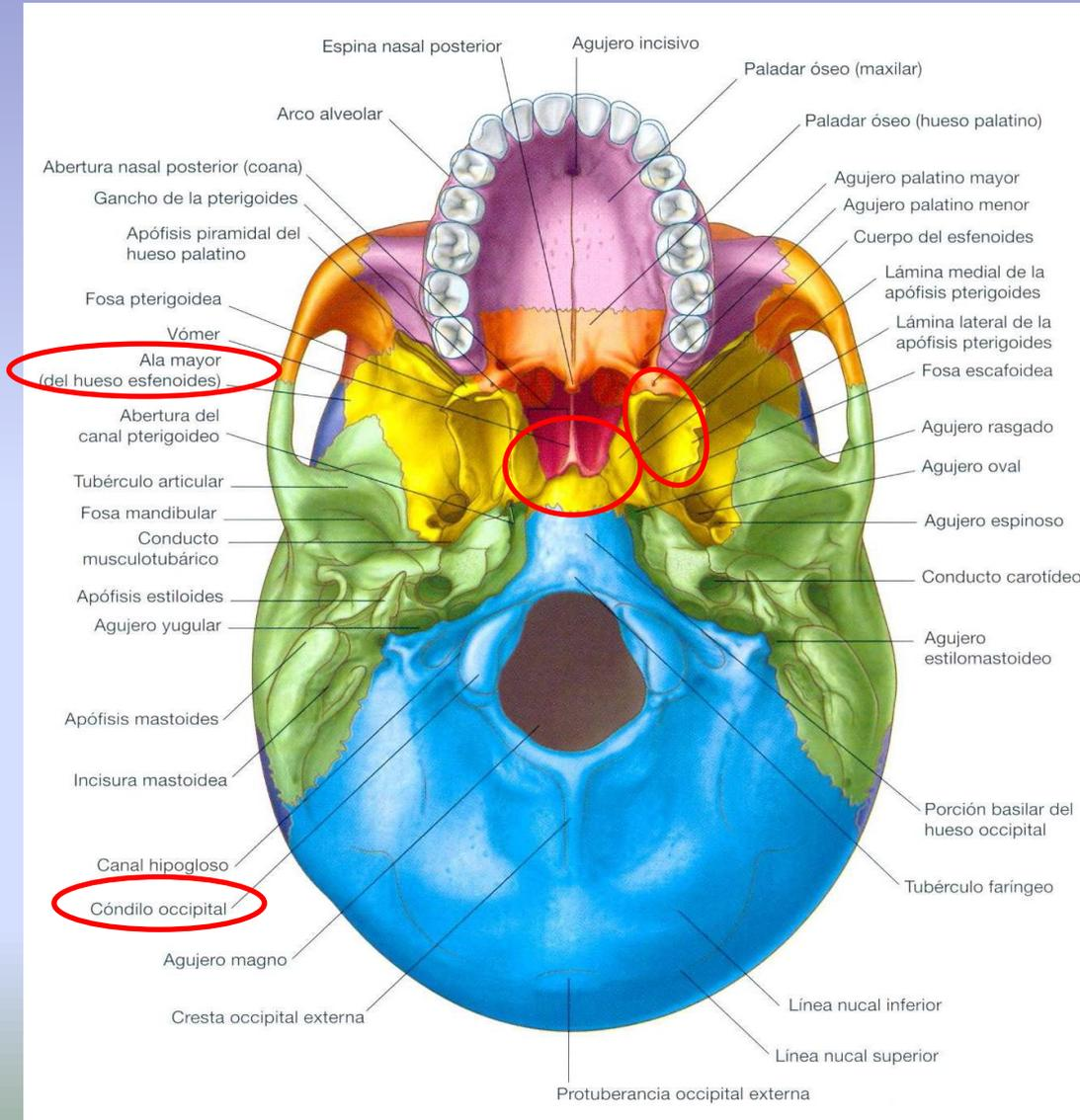

Hueso Etmoides



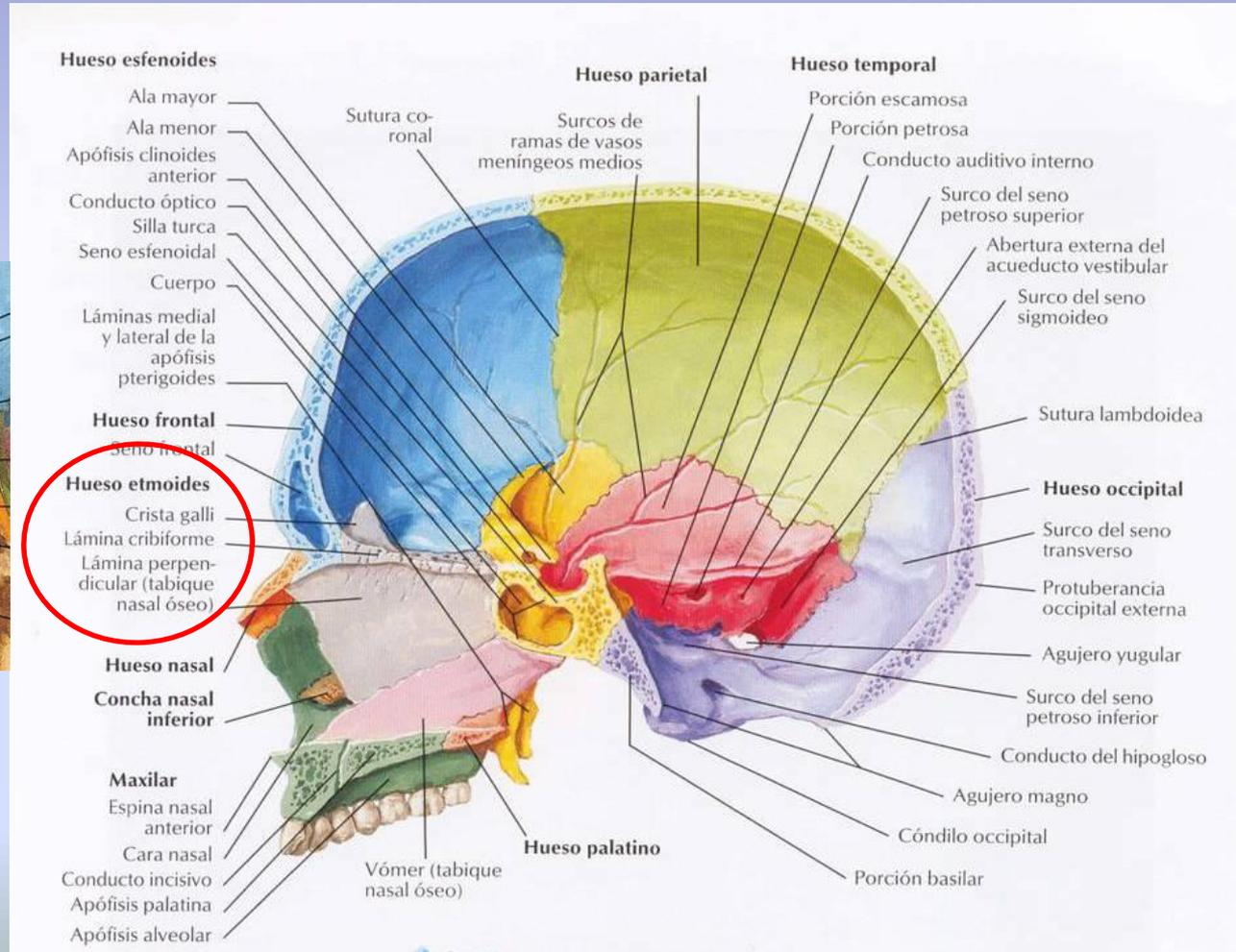

Hueso Occipital



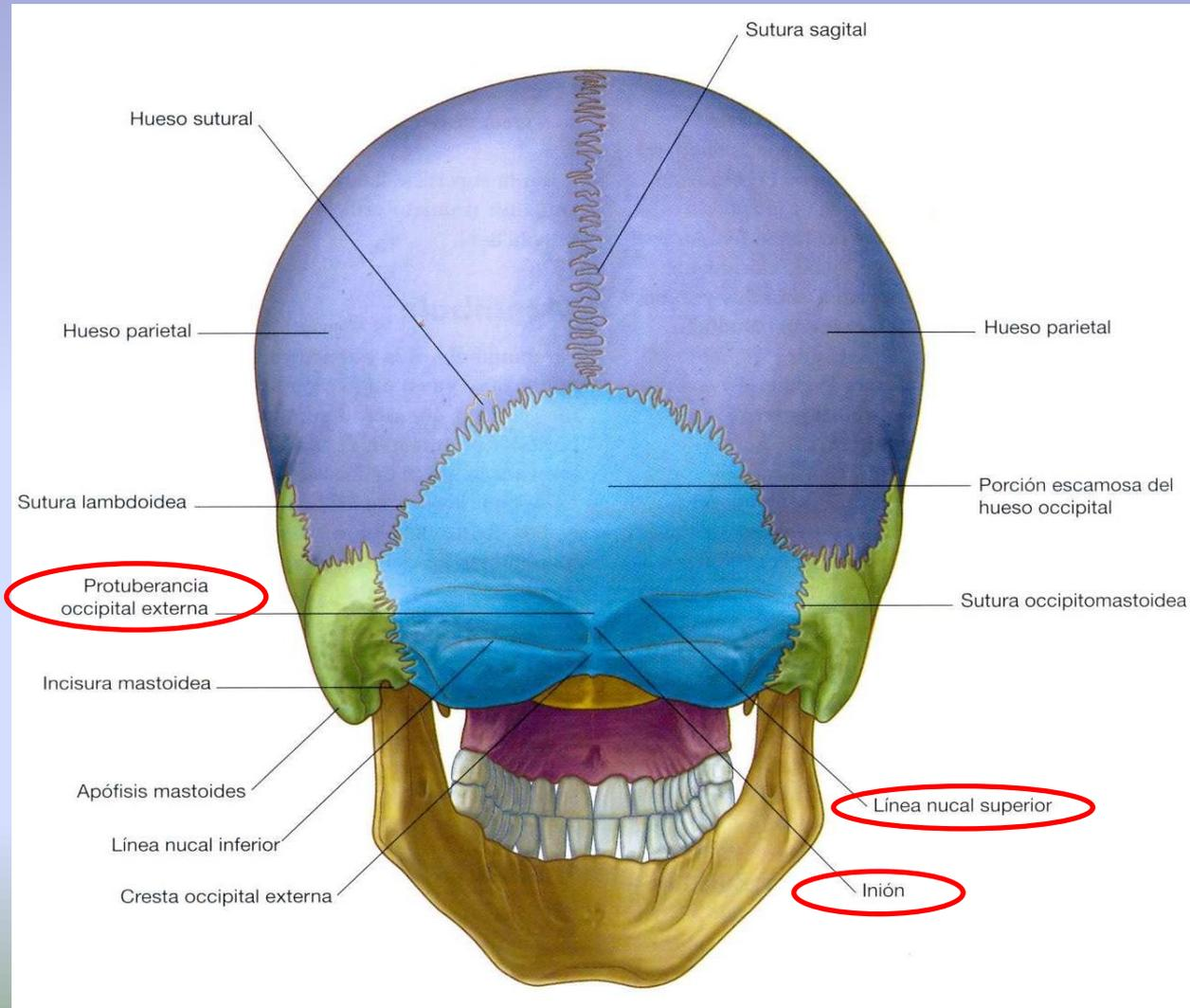

Huesos Palatinos



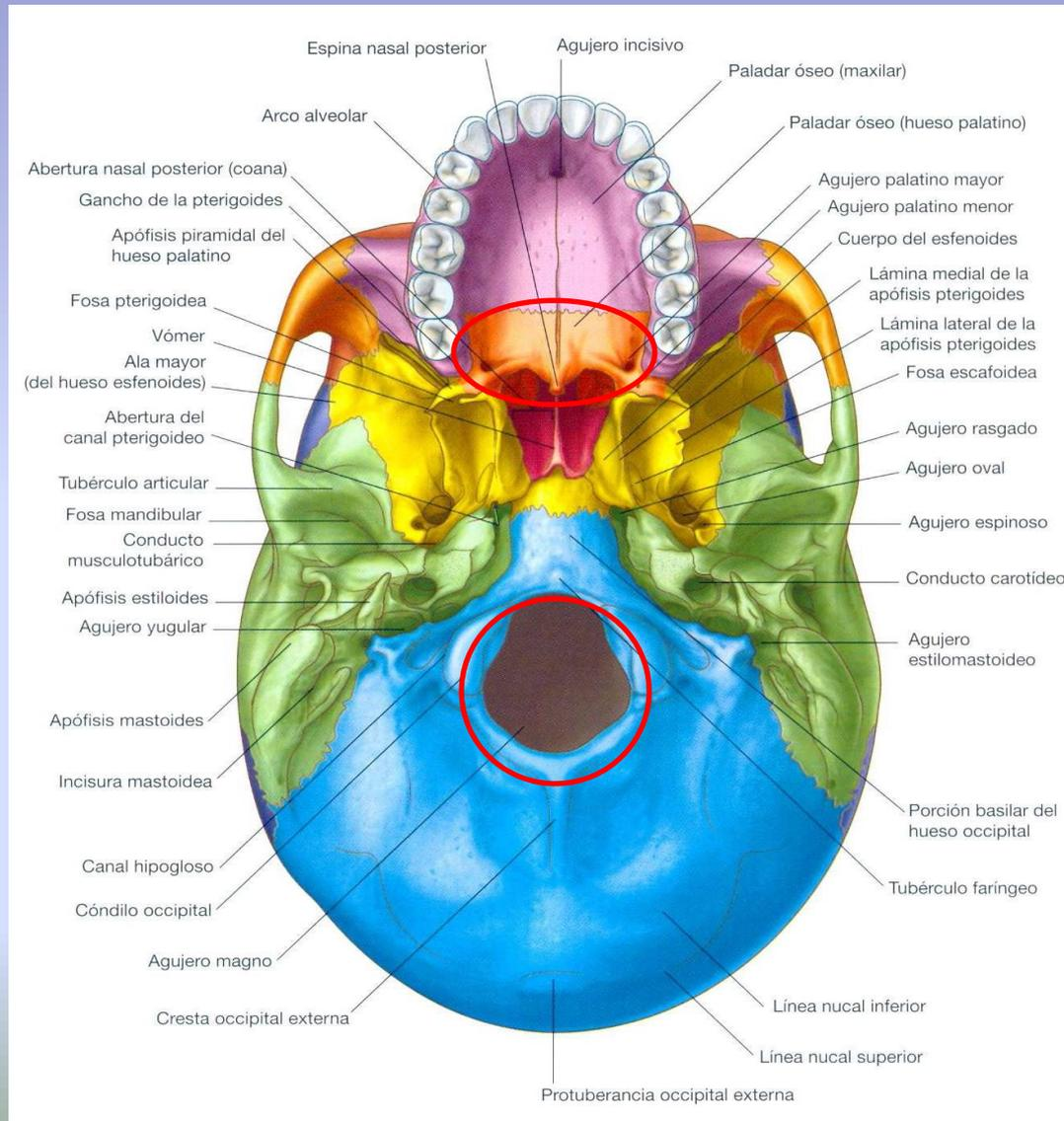

Referencias óseas del cráneo

