

Pie

- Huesos del pie:

- Tarso:

- Grupo proximal:

- Talo
 - Calcáneo



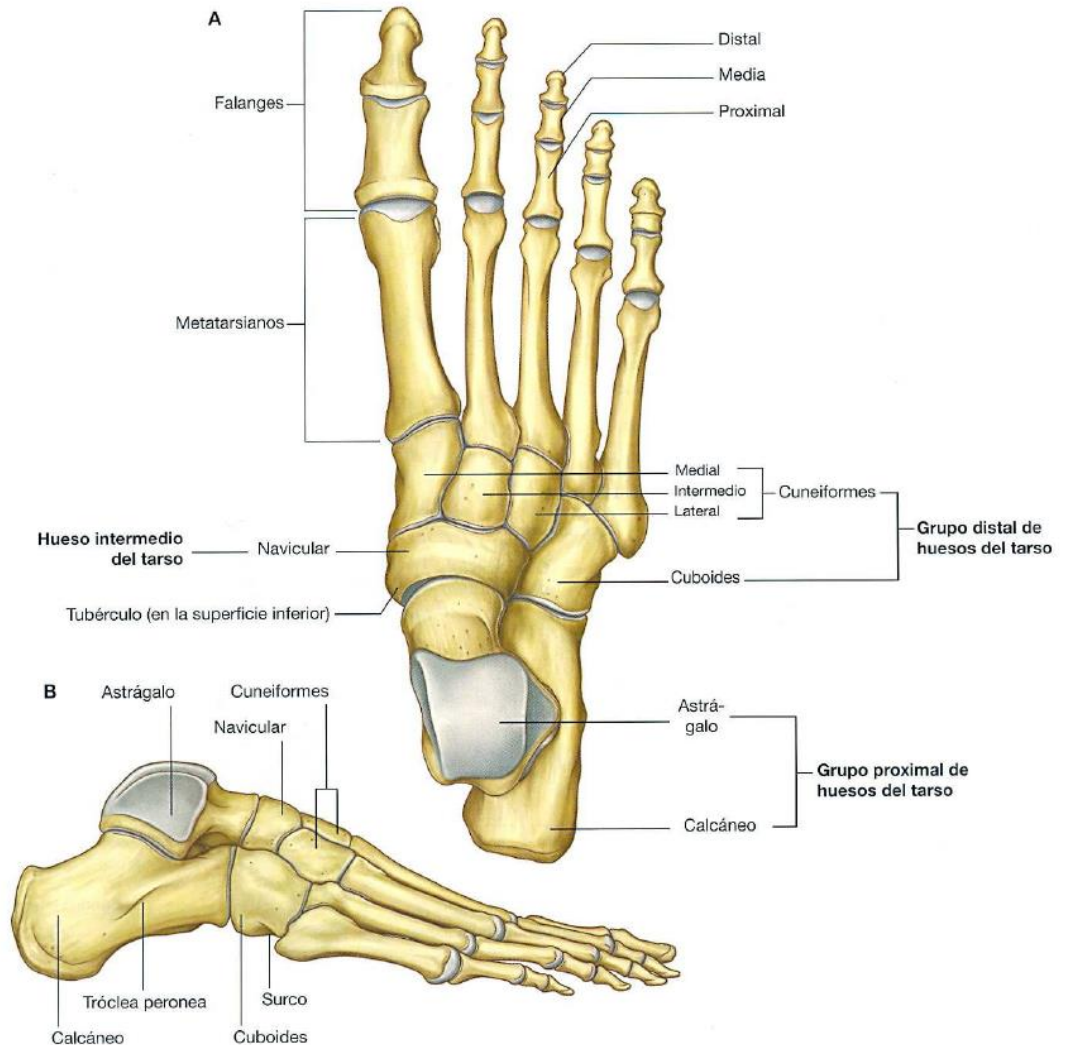

- Talo



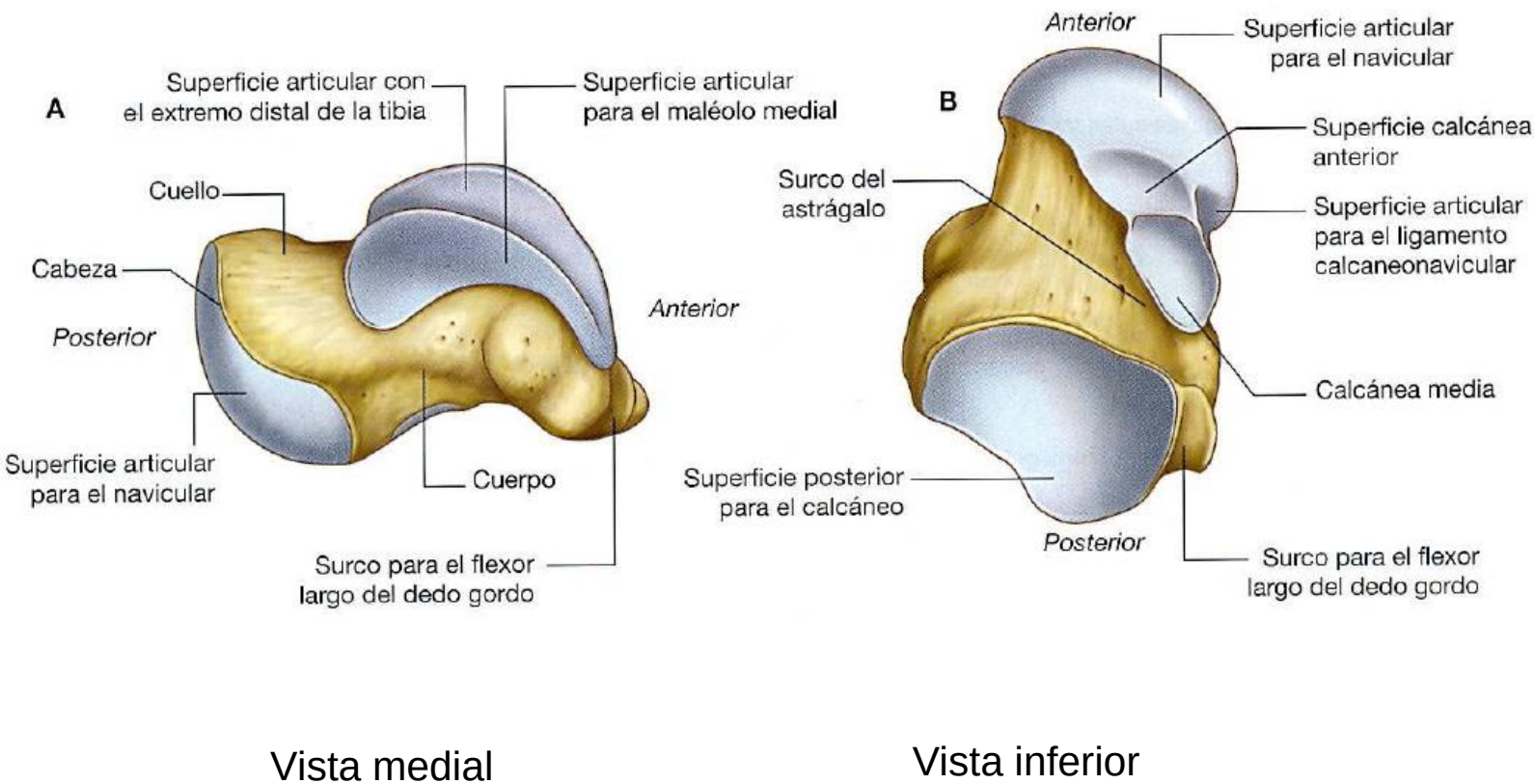

- Calcáneo:



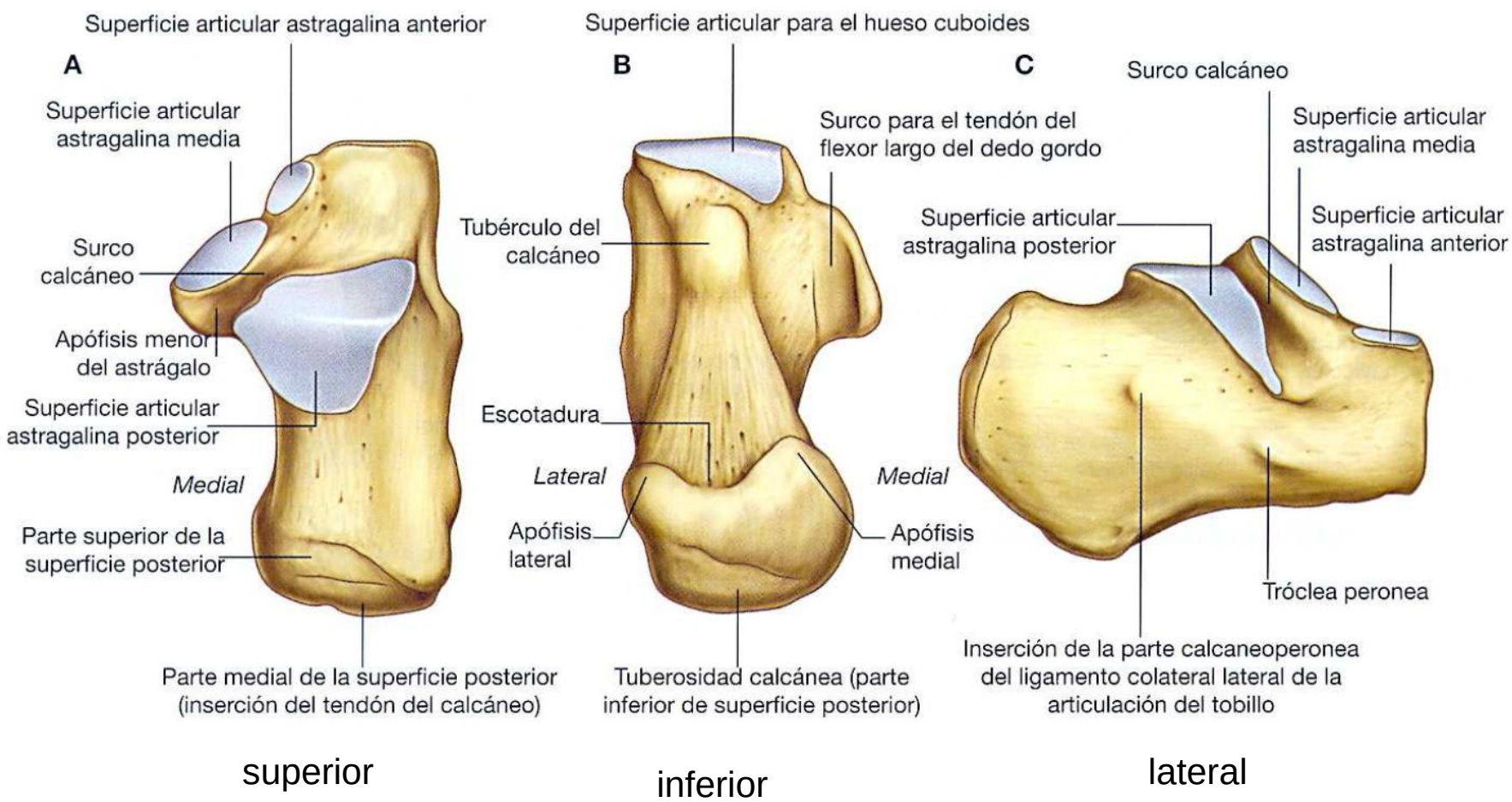

- Hueso intermedio del tarso:
 - Navicular
- Grupo distal del tarso:
 - Cuboides
 - 3 cuneiformes: medial, intermedio, lateral



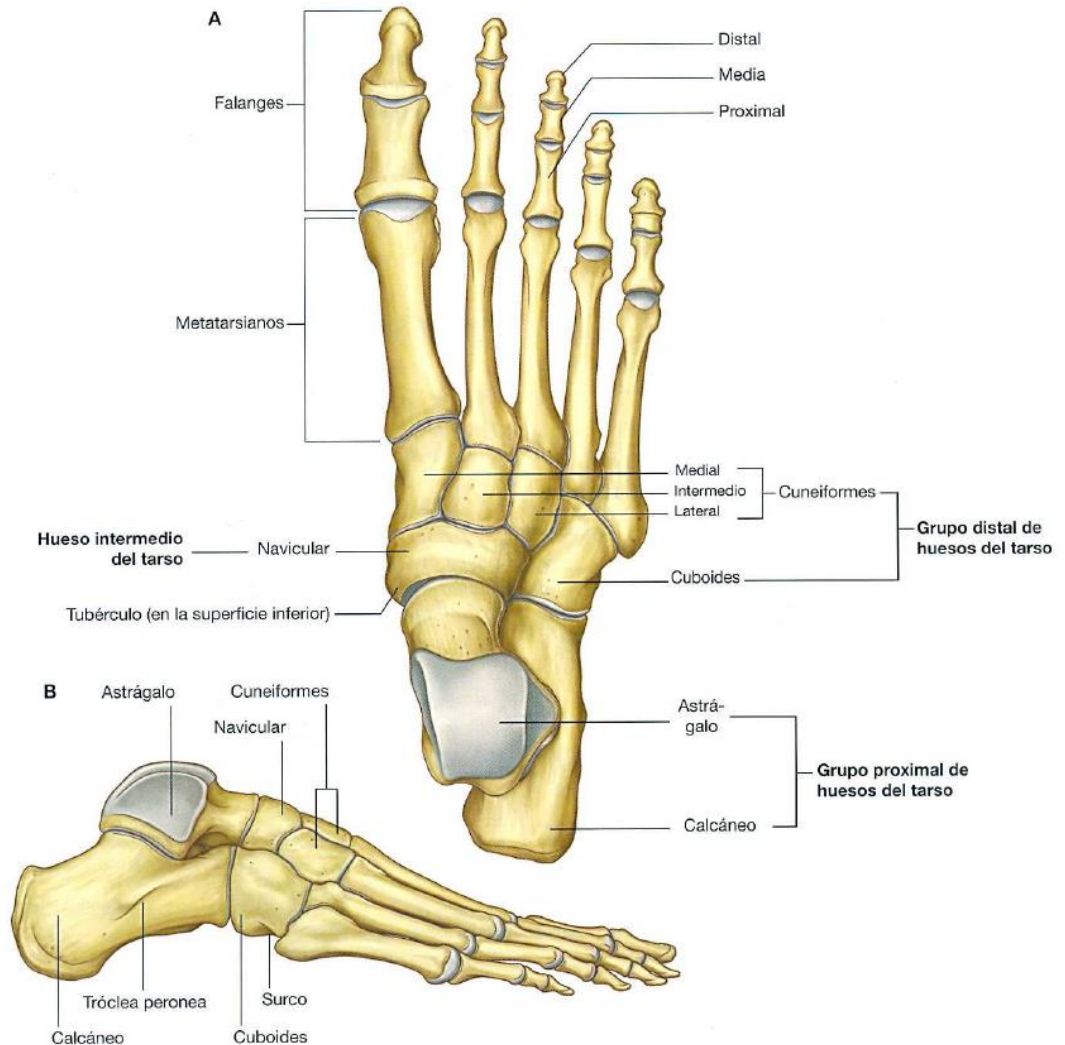

- Metatarsianos:
 - Cabeza
 - Diáfisis
 - Base proximal
- Falanges:
 - Base
 - Diáfisis
 - Cabeza distal

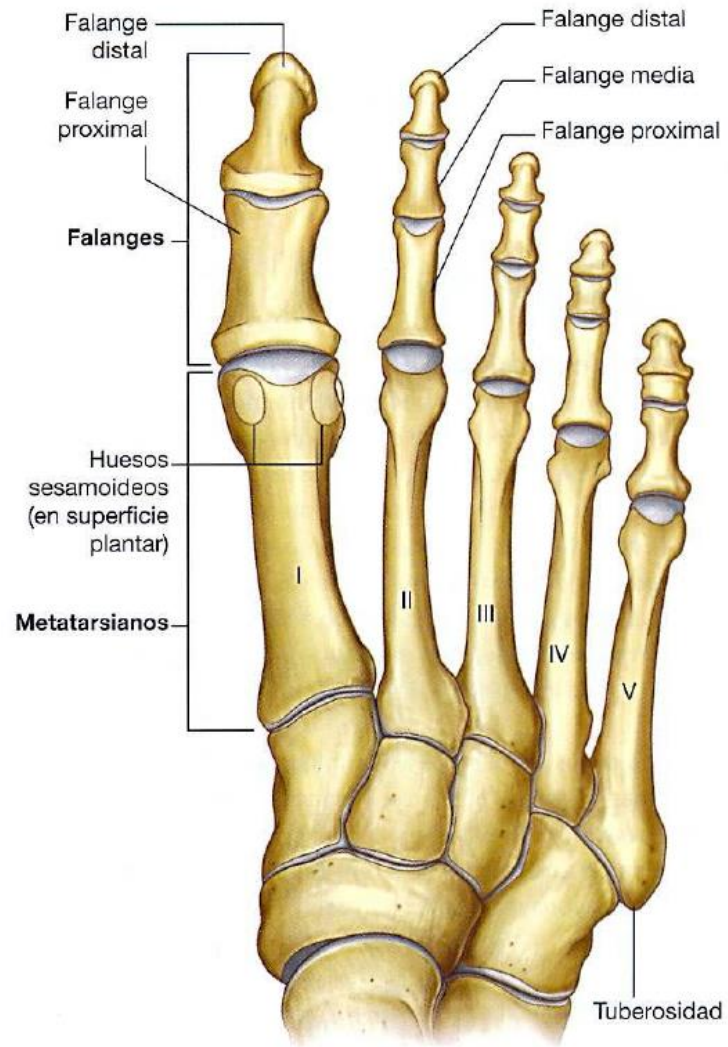

Articulación del tobillo





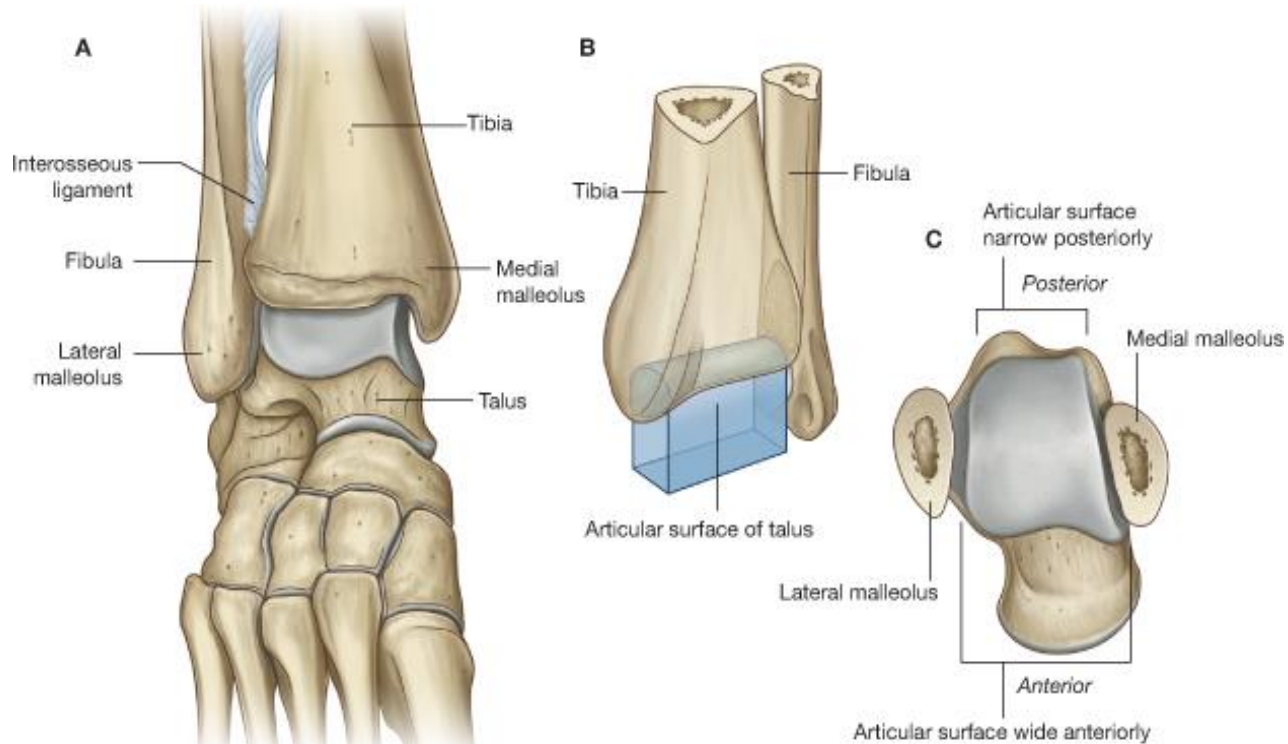

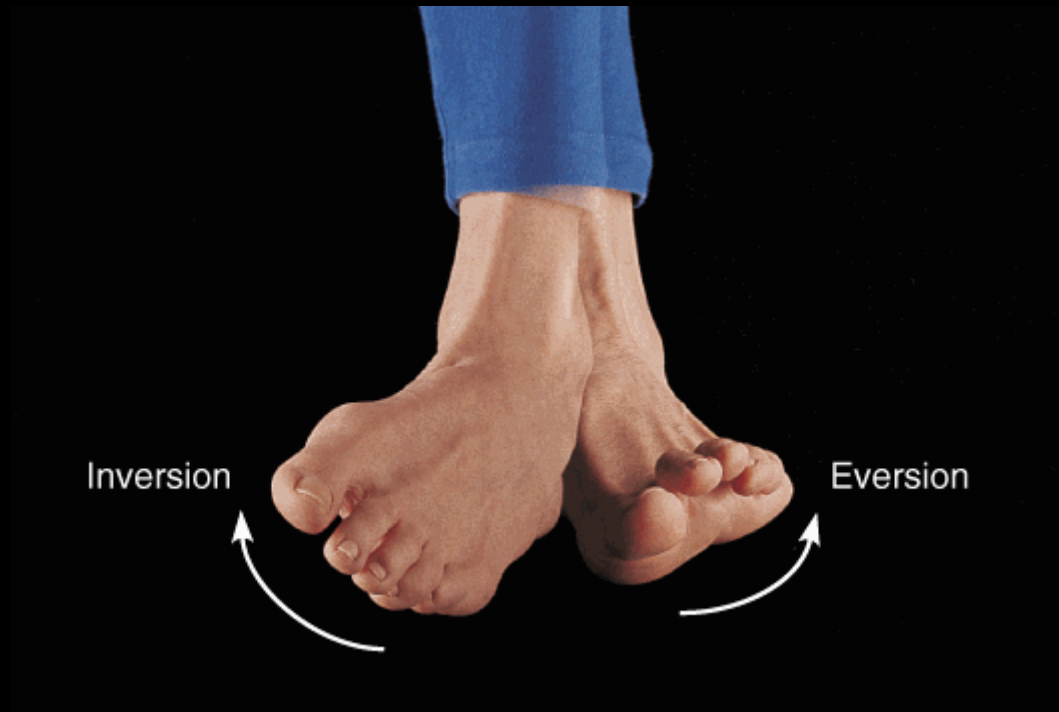

Ligamento deltoideo



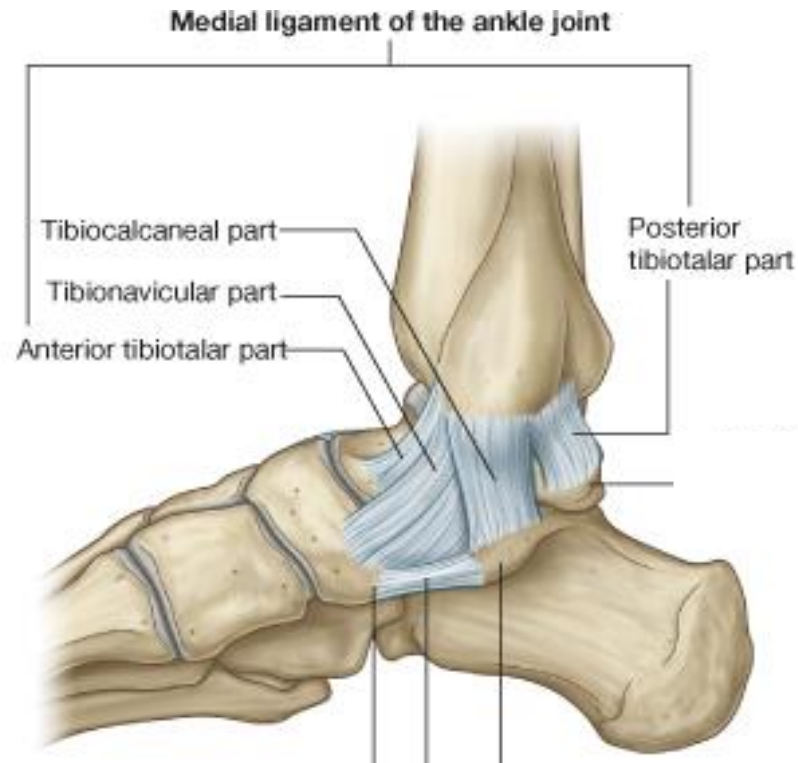

Ligamentos laterales

